

In Vivo Measurement of Tau Depositions in Anti-IgLON5 Disease Using [^{18}F]PI-2620 PET

Hendrik Theis, MD, Gérard N. Bischof, PhD, Norbert Brüggemann, MD, Justina Dargvainiene, MD, Alexander Drzezga, MD, Thomas Grüter, MD, Jan Lewerenz, MD, Frank Leyboldt, MD, Bernd Neumaier, PhD, Klaus-Peter Wandinger, MD, Ilya Aizenberg, MD, and Thilo van Eimeren, MD

Correspondence

Dr. van Eimeren
thilo.van-eimeren@uk-koeln.de

Neurology® 2023;101:e2325-e2330. doi:10.1212/WNL.0000000000207870

Abstract

Objectives

Anti-IgLON5 disease is a recently discovered neurologic disorder combining autoimmunity and neurodegeneration. Core manifestations include sleep disorders, bulbar symptoms, gait abnormalities, and cognitive dysfunction, but other presentations have been reported. Hallmarks are autoantibodies targeting the neuronal surface protein IgLON5, a strong human leukocyte antigen system Class II association, and brainstem and hypothalamus-dominant tau deposits. The purpose of this cohort study was to visualize tau deposition in vivo with the second-generation tau-PET tracer.

Methods

A cohort of 4 patients with anti-IgLON5 disease underwent a dynamic PET scan with [^{18}F]PI-2620. One patient received a follow-up scan. Z-deviation maps and a 2-sample *t* test in comparison with healthy controls (*n* = 10) were performed. Antibody titers, neurofilament light chain, and disease duration were correlated with brainstem binding potentials.

Results

Patients demonstrated increased [^{18}F]PI2620 tau binding potentials in the pons, dorsal medulla, and cerebellum. The longitudinal scan after 28 months showed an increase of tracer uptake in the medulla despite immunotherapy. Higher antibody titers and neurofilament light chain correlated with higher tracer retention.

Discussion

The results indicate that tau depositions in anti-IgLON5 disease can be visualized with [^{18}F]PI-2620 and might correlate with the extent of disease. For validation, a larger longitudinal study is necessary.

Introduction

Anti-IgLON5 disease is a recently described disease with various symptoms such as parasomnia, sleep apnea, and stridor.¹ It displays features of an autoimmune and neurodegenerative disorder: The presence of autoantibodies against the neuronal surface protein IgLON5 and the association with HLA-DRB1*10:01 and HLA-DQB1*05:01 alleles of the human leukocyte antigen system are hallmarks of an autoimmune etiology. Tau deposits—especially in the hypothalamus and tegmentum of the brainstem²—point toward neurodegenerative mechanisms.

From the Multimodal Neuroimaging Group (H.T., G.N.B., A.D., T.v.E.), Department of Nuclear Medicine, and Department of Neurology (H.T., T.v.E.), Faculty of Medicine and University Hospital Cologne, University of Cologne; Molecular Organization of the Brain (G.N.B., A.D.), Institute for Neuroscience and Medicine (INM-2), Forschungszentrum Jülich; Department of Neurology (N.B.), Faculty of Medicine and University Hospital Schleswig Holstein (Lübeck), University of Lübeck; Institute of Clinical Chemistry (J.D., F.L., K.-P.W.), University Hospital Schleswig Holstein, Kiel/Lübeck German Center for Neurodegenerative Diseases (DZNE) (A.D.), Bonn-Cologne; Department of Neurology (T.G., I.A.), Faculty of Medicine and St. Josef-Hospital, Ruhr University Bochum; Department of Neurology (J.L.), Faculty of Medicine and University Hospital Ulm, Ulm University; Department of Neurology (F.L.), Faculty of Medicine and University Hospital Schleswig Holstein, Kiel University; Nuclear Chemistry (B.N.), Institute for Neuroscience and Medicine (INM-5), Forschungszentrum Jülich; and Institute of Radiochemistry and Experimental Molecular Imaging (B.N.), Faculty of Medicine and University Hospital Cologne, University of Cologne, Germany.

Go to [Neurology.org/N](https://www.neurology.org/N) for full disclosures. Funding information and disclosures deemed relevant by the authors, if any, are provided at the end of the article.

The Article Processing Charge was funded by the authors.

This is an open access article distributed under the terms of the Creative Commons Attribution-NonCommercial-NoDerivatives License 4.0 (CC BY-NC-ND), which permits downloading and sharing the work provided it is properly cited. The work cannot be changed in any way or used commercially without permission from the journal.

The diagnosis of anti-IgLON5 disease is made by detection of IgLON5 autoantibodies³ or postmortem on neuropathologic criteria.² The only way to measure tau depositions in anti-IgLON5 disease antemortem is molecular imaging. [18F]PI2620 is a second-generation tau-PET tracer with low off-target binding.⁴ Only 1 case of tau-PET imaging has been reported in anti-IgLON5 disease. The first-generation tau tracer [18F]THK-5351 with known unspecific binding patterns⁵ showed increased binding in the cerebellum and brainstem.⁶

The objective of this exploratory study was to examine whether [18F]PI2620 is able to detect cerebral tau deposits in patients with anti-IgLON5 disease in vivo.

Methods

Standard Protocol Approvals, Registrations, and Patient Consents

Patients had been included in the German Network for Research on Autoimmune Encephalitis (GENERATE). Initial institutional review board (IRB) approval was given by the ethical advisory board of the University of Luebeck, Germany (reference number: 13-162), and GENERATE was approved by IRBs of all actively recruiting centers. The study was performed according to the Declaration of Helsinki. Written informed consent was given before enrollment in the registry.

Cohort

Four patients with the diagnosis of anti-IgLON5 disease received [18F]PI-2620 PET at the University Hospital of Cologne. An established healthy control data set was used.⁴ Clinical information is given below.

Image Acquisition and Preprocessing

All patients underwent a 90-minute dynamic PET scan with [18F]PI2620. Patient 2 returned for a follow-up after 28 months. PET was performed on a Siemens mCT PET scanner (Siemens, Erlangen, Germany). SPM12 was used for preprocessing. Binding potential maps were calculated with the Simplified Reference Tissue Model 2 in QModeling.^{7,8} Regions of interest (ROIs) were chosen according to neuropathologic criteria.² The bilateral paracentral gyrus was chosen as the reference region because a 2-sample test between patients and healthy controls using SPM12 showed relatively higher tracer binding in controls.⁹

Voxel-Wise and ROI-Based Statistical Analyses

Time from symptom onset until PET was calculated. A 2-sample *t* test and χ^2 test were performed for differences in age and sex. Normal distribution of clinical and ROI data was checked by using the Shapiro-Wilks test.

We calculated individual z-deviation maps (patients > healthy controls) using MATLAB (R2017b). For patient 2, we calculated the percentage Δ Image of the binding potential images:

$$\Delta\text{Image} = \left(\frac{\text{Image}_{\text{Follow-up}} - \text{Image}_{\text{Baseline}}}{\text{Image}_{\text{Baseline}}} \right) \times 100 \quad (1)$$

A pseudo *t* test was calculated between patients and controls in Statistical NonParametric Mapping (SnPM).¹⁰ For regions with an a priori hypothesis according to the neuropathologic criteria, we accepted *p* < 0.001 uncorrected because of the small sample size.

In the resulting region, we extracted the mean binding potential with REX.¹¹ Using SPSS (version: 28.0.1.0), we performed Pearson correlations with binding potential and antibody titer and neurofilament light chain (NfL) in serum, disease duration, and untreated disease duration.

We performed a ROI analysis of the brainstem using the BrainstemNavigator¹² including the following subregions: vestibular nuclei complex, pedunclopontine nuclei, periaqueductal gray, dorsal raphe, laterodorsal tegmental nuclei, and viscerosensory motor nuclei complex.

Data Availability

Data will be made available on reasonable request.

Results

Characterization of the Cohort

The cohort consisted of 3 male patients and 1 female patient. The mean age was 66 years (range: 55–81 years).

Patient 1

The patient had vertical gaze palsy, dysphagia, dysarthria, gait instability, and day-time sleepiness for 5 years. Antibodies were 1:3,200 in serum and 1:3,200 in CSF. The haplotypes present were HLA-DRB*10:01 and HLA-DQB1*05:01. Immunosuppression (2 years after symptom onset) included IV immunoglobulins (IVIgs) monthly and azathioprine. There was a decrease in antibody titer in serum (1:1,000). Dysphagia and dysarthria improved under immunotherapy.

Patient 2

Patient 2 had diplopia, square wave jerks, fasciculations, postural arm tremor, gait instability, and sleep apnea for 1 year. Antibodies were 1:1,000 in serum and 1:1,000 in CSF. The HLA-DRB*10:01 haplotype was present. Immunotherapy (6 months after symptom onset) included 2 high-dose methylprednisolone pulses (1 g for 5 days), followed by oral prednisolone, IVIg, and azathioprine. There was improvement of double visions. Antibodies in follow-up were 1:1,000 in serum and 1:10 in CSF.

Patient 3

This patient had diplopia, square wave jerks, cognitive decline, and gait disturbance for 4 years. Polysomnography revealed sleep apnea. Antibodies were 1:320 in serum and 1:100 in CSF. HLA-DRB*10:01 and HLA-DQB1*05:01 haplotypes were found. Immunotherapy (8 months after symptom onset) included methylprednisolone pulse therapy and rituximab. Antibodies in follow-up were between 1:3,200 and 1:10,000 in serum. The clinical course was unchanged.

Figure 1 Individual Z-Deviation Maps of [¹⁸F]PI-2620 Binding Potential



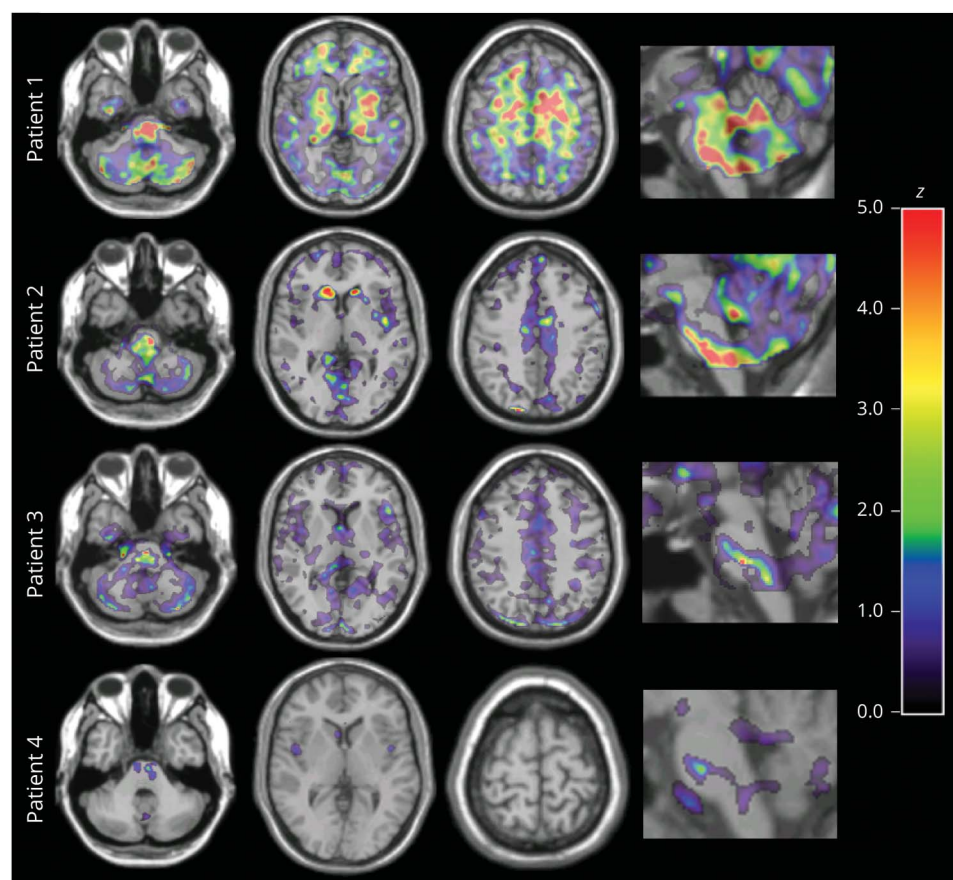

Contrasts: patients > healthy controls.

Patient 4

The patient had right fourth cranial nerve palsy for 6 months. Antibodies were 1:32 in serum; no antibodies were found in

CSF. The HLA-DQB1*05:01 haplotype was present. Immunotherapy (1 month after symptom onset) included methylprednisolone pulse and IVIGs. Antibodies in follow-up were 1:

Figure 2 Longitudinal Tau Imaging



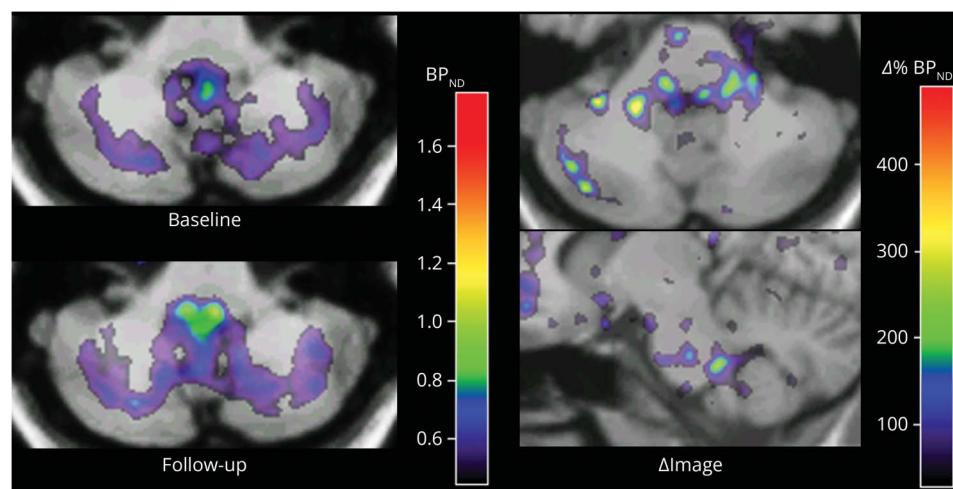

Voxel-wise binding potential map of patient 2 at baseline and after 28 months (left side). The Δ Image shows a regional increase of tau deposition over time in the dorsal medulla oblongata and cerebellum in percent. Δ Image = $(\text{Image}_{\text{Follow-up}} - \text{Image}_{\text{Baseline}}) / \text{Image}_{\text{Baseline}} \times 100$ (right side).

Figure 3 The Link Between Tau-PET and Clinical Data



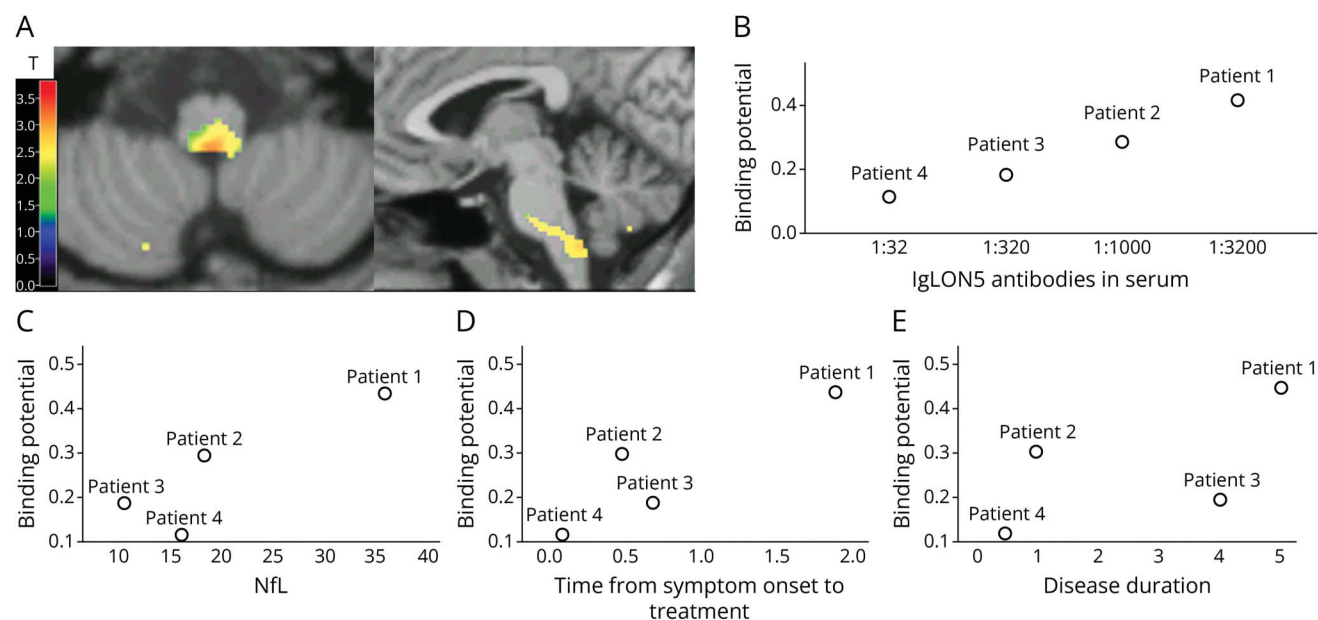

(A) Two-sample *t* test between the voxel-wise binding potential maps of patients and healthy controls in SnPM. Contrast: patients > healthy controls. For illustrative purposes, the threshold was set to $p < 0.05$ uncorrected. (B–E) Scatterplots of mean binding potential in the brainstem clusters of the 2-sample *t* test and IgLON5 antibodies in serum (B), neurofilament light chain (NfL) in the serum (pg/mL) (C), time from symptom onset to treatment initiation in years (D), and disease duration in years (E). A figure with age-corrected z-scores of NfL and binding potential is in eFigure 1 (links.lww.com/WNL/D169).¹⁵

100 in serum. The patient developed severe sleep apnea and vertical gaze palsy.

Healthy Controls

There were 6 male and 4 female healthy controls. Their mean age was 59 years (range 50–75 years). No significant differences were observed between patients and controls concerning age and biological sex in the 2-sample *t* test ($p = 0.277$) and χ^2 test ($p = 0.597$).

Imaging Results

Voxel-Wise

Individual z-deviation maps are presented in Figure 1. All 3 patients with an extended clinical phenotype showed a brainstem-dominant but widespread uptake. Patient 4, with a more restricted clinical phenotype, demonstrated only slight uptake in the brainstem. Visual inspection of the follow-up scan revealed an increase in tau depositions in the medulla (Figure 2).

Patients had higher binding potentials than controls in the dorsal medulla ($x = 2, y = -40, z = -56$, pseudo- $T = 3.02$), pons ($x = -4, y = -22, z = -42$, pseudo- $T = 3.17$), and cerebellum ($x = -34, y = -82, z = -44$, pseudo- $T = 3.18$) (Figure 3A). There was a positive correlation between binding potential and IgLON5 antibody titers in serum ($R = 0.96, p = 0.04$) (Figure 3B) and a trend of significant correlation between binding potential and NfL ($R = 0.87, p = 0.13$) (Figure 3C, see also eFigure 1, links.lww.com/WNL/D169). There was no correlation between binding potential and duration from symptom onset until treatment initiation and disease duration (Figure 3, D and E).

ROI-Based

Two-sample *t* test revealed that patients had a higher binding potential than controls in the viscerosensory motor nuclei complex ($p = 0.019$) consolidated by a strong effect size ($g = 1.294$). No other significant difference between patients and controls was found.

Discussion

We could demonstrate that in vivo tau-imaging using [18F]PI2620-PET corresponds to postmortem tau depositions of a previous study and extent of disease in a small cohort of patients with anti-IgLON5 disease.² The ROI analysis revealed tau depositions in the viscerosensory motor nuclei complex, lesions of which have been associated with disruptions of sleep and alertness, autonomic dysregulation, vertigo, and impaired control of eye movements and gait.¹³

We observed 2 associations with brainstem tracer uptake: Severity of clinical symptoms was associated with tau deposition on a descriptive level. The antibody titer in serum, which has been observed to correlate with limited/extensive disease,³ showed a strong positive association with tracer uptake in the brainstem. This was emphasized by a strong correlation between NfL and tracer uptake. The follow-up scan available in patient 2 showed an increase in tau depositions in the medulla although symptoms and the antibody titer improved. This observation of tau deposition being a late aspect of disease manifestation possibly secondary to autoantibody-induced tau hyperphosphorylation is in line with a recent neuropathologic study observing lack of tau

deposition in an early disease stage.¹⁴ This might explain the dissociation of clinical course and imaging.

Our report is limited by the small sample size and the exploratory nature of the analysis. We reported results with liberal statistical thresholds. The PET results were not confirmed by neuropathology. Ongoing data collection may overcome these limitations.

We infer that [18F]PI-2620 is able to detect tau depositions in anti-IgLON5 disease and likely reflects extent of manifest tissue pathology.

Acknowledgement

We thank Life Molecular Imaging for providing the precursor for the production of [18F]PI-2620.

Study Funding

This study was funded by the Deutsche Forschungsgemeinschaft (DFG, German Research Foundation) (Project No. 413543196). GENERATE is supported by the German Ministry of Education and Research (BMBF, 01GM1908 and 01GM2208). H. Theis was supported by the program for rotation positions/Faculty of Medicine/University of Cologne and by the Cologne Clinician Scientist Program (CCSP)/Faculty of Medicine/University of Cologne (Project No. 413543196). The production of the tracer and the work of G.N. Bischof and A. Drzezga were funded by the Deutsche Forschungsgemeinschaft - Project-ID 431549029 - SFB 1451.

Disclosure

H. Theis and G.N. Bischof report no disclosures relevant to the manuscript. N. Brüggemann received honoraria from Abbott, Abbvie, Biogen, Biomarin, Bridgebio, Centogene, and Zambon. N. Brüggemann was supported by the DFG (BR4328.2-1, GRK1957), the Michael J Fox Foundation, and the EU Joint Programme-Neurodegenerative Disease Research (JPND). J. Dargvainiene, and T. Grüter report no disclosures relevant to the manuscript. A. Drzezga received research support from Siemens, Healthineers, Life Molecular Imaging, GE Healthcare, AVID Radiopharmaceuticals, Sofie, Eisai, Novartis/AAA, and Deutsche Forschungsgemeinschaft - Project-ID 431549029 - SFB 145. Speaker honorary/advisory boards: Siemens Healthineers, Sanofi, GE Healthcare, Biogen, Novo Nordisk, Invicro, Novartis/AAA, and Bayer Vital. Stock: Siemens Healthineers and Lantheus Holding. J. Lewerenz received speaker fees or travel compensation from the International Parkinson and Movement Disorder Society and the Cure Huntington's Disease Initiative (CHDI). His institution has been reimbursed for his role as a principal investigator in trials for UCB and CHDI. His research is funded by the European Huntington's Disease Initiative and Ministry for Education and Research Baden-Wuerttemberg, outside the submitted work, and the German Federal Ministry of Education and Research (BMBF). He works for an academic institution, which also offers commercial antibody testing. F. Leypoldt reports having received speaker's honoraria and travel support from Grifols, Roche, Alexion, and Biogen. He is part of an advisory board to Roche and Biogen and works for an academic institution offering commercial

antibody testing. B. Neumaier, K.P. Wandinger, and I. Ayzenberg report no disclosures relevant to the manuscript. T. van Eimeren received honoraria and speaker fees from Orion Pharma, Lundbeck Pharma, Atheneum, and the International Movement Disorders Society. He receives a stipend for consultancy work from the Lundbeck Foundation. Multiple unrelated research projects are currently supported by the German Research Foundation. Go to [Neurology.org/N](https://www.neurology.org/N) for full disclosures.

Publication History

Received by *Neurology* June 1, 2023. Accepted in final form August 22, 2023. Submitted and externally peer reviewed. The handling editor was Deputy Editor Olga Ciccarelli, MD, PhD, FRCP.

Appendix Authors

Name	Location	Contribution
Hendrik Theis, MD	Multimodal Neuroimaging Group, Department of Nuclear Medicine, and Department of Neurology, Faculty of Medicine and University Hospital Cologne, University of Cologne, Germany	Drafting/revision of the manuscript for content, including medical writing for content; major role in the acquisition of data; study concept or design; analysis or interpretation of data
Gérard N. Bischof, PhD	Multimodal Neuroimaging Group, Department of Nuclear Medicine, Faculty of Medicine and University Hospital Cologne, University of Cologne; Molecular Organization of the Brain, Institute for Neuroscience and Medicine (INM-2), Forschungszentrum Jülich, Germany	Drafting/revision of the manuscript for content, including medical writing for content; study concept or design; analysis or interpretation of data
Norbert Brüggemann, MD	Department of Neurology, Faculty of Medicine and University Hospital Schleswig Holstein (Lübeck), University of Lübeck, Germany	Drafting/revision of the manuscript for content, including medical writing for content; major role in the acquisition of data; study concept or design
Justina Dargvainiene, MD	Institute of Clinical Chemistry, University Hospital Schleswig Holstein, Kiel/Lübeck, Germany	Major role in the acquisition of data
Alexander Drzezga, MD	Multimodal Neuroimaging Group, Department of Nuclear Medicine, Faculty of Medicine and University Hospital Cologne, University of Cologne; German Center for Neurodegenerative Diseases (DZNE), Bonn-Cologne; Molecular Organization of the Brain, Institute for Neuroscience and Medicine (INM-2), Forschungszentrum Jülich, Germany	Drafting/revision of the manuscript for content, including medical writing for content; study concept or design
Thomas Grüter, MD	Department of Neurology, Faculty of Medicine and St. Josef-Hospital, Ruhr University Bochum, Germany	Drafting/revision of the manuscript for content, including medical writing for content; major role in the acquisition of data; study concept or design

Continued

Appendix (continued)

Name	Location	Contribution
Jan Lewerenz, MD	Department of Neurology, Faculty of Medicine and University Hospital Ulm, Ulm University, Germany	Drafting/revision of the manuscript for content, including medical writing for content; major role in the acquisition of data; study concept or design; analysis or interpretation of data
Frank Leyboldt, MD	Institute of Clinical Chemistry, University Hospital Schleswig Holstein, Kiel/Lübeck; Department of Neurology, Faculty of Medicine and University Hospital Schleswig Holstein, Kiel University, Germany	Drafting/revision of the manuscript for content, including medical writing for content; major role in the acquisition of data; study concept or design; analysis or interpretation of data
Bernd Neumaier, PhD	Nuclear Chemistry, Institute for Neuroscience and Medicine (INM-5), Forschungszentrum Jülich; Institute of Radiochemistry and Experimental Molecular Imaging, Faculty of Medicine and University Hospital Cologne, University of Cologne, Germany	Major role in the acquisition of data; study concept or design
Klaus-Peter Wandinger, MD	Institute of Clinical Chemistry, University Hospital Schleswig Holstein, Kiel/Lübeck, Germany	Major role in the acquisition of data; analysis or interpretation of data
Ilya Ayzenberg, MD	Department of Neurology, Faculty of Medicine and St. Josef-Hospital, Ruhr University Bochum, Germany	Drafting/revision of the manuscript for content, including medical writing for content; major role in the acquisition of data; analysis or interpretation of data
Thilo van Eimeren, MD	Multimodal Neuroimaging Group, Department of Nuclear Medicine, and Department of Neurology, Faculty of Medicine and University Hospital Cologne, University of Cologne, Germany	Drafting/revision of the manuscript for content, including medical writing for content; major role in the acquisition of data; study concept or design; analysis or interpretation of data

References

1. Sabater L, Gaig C, Gelpi E, et al. A novel non-rapid-eye movement and rapid-eye-movement parasomnia with sleep breathing disorder associated with antibodies to IgLON5: a case series, characterisation of the antigen, and post-mortem study. *Lancet Neurol*. 2014;13(6):575-586. doi:10.1016/S1474-4422(14)70051-1
2. Gelpi E, Höftberger R, Graus F, et al. Neuropathological criteria of anti-IgLON5-related tauopathy. *Acta Neuropathol*. 2016;132(4):531-543. doi:10.1007/s00401-016-1591-8
3. Gaig C, Graus F, Compta Y, et al. Clinical manifestations of the anti-IgLON5 disease. *Neurology*. 2017;88(18):1736-1743. doi:10.1212/WNL.0000000000003887
4. Brendel M, Barthel H, van Eimeren T, et al. Assessment of 18F-PI-2620 as a biomarker in progressive supranuclear palsy. *JAMA Neurol*. 2020;77(11):1408-1419. doi:10.1001/jamaneurol.2020.2526
5. Bischof GN, Dösch A, Boccardi M, et al. Clinical validity of second-generation tau PET tracers as biomarkers for Alzheimer's disease in the context of a structured S-phase development framework. *Eur J Nucl Med Mol Imaging*. 2021;48(7):2110-2120. doi:10.1007/s00259-020-05156-4
6. Schöberl F, Levin J, Remi J, et al. IgLON5: a case with predominant cerebellar tau deposits and leptomeningeal inflammation. *Neurology*. 2018;91(4):180-182. doi:10.1212/WNL.0000000000005859
7. Song M, Beyer L, Kaiser L, et al. Binding characteristics of [18F]PI-2620 distinguish the clinically predicted tau isoform in different tauopathies by PET. *J Cereb Blood Flow Metab*. 2021;41(11):2957-2972. doi:10.1177/0271678X211018904
8. López-González FJ, Paredes-Pacheco J, Thurnhofer-Hemsi K, et al. QModeling: a multiplatform, easy-to-use and open-source toolbox for PET kinetic analysis. *Neuroinformatics*. 2019;17(1):103-114. doi:10.1007/s12021-018-9384-y
9. Yakushev I, Landvogt C, Buchholz H-G, et al. Choice of reference area in studies of Alzheimer's disease using positron emission tomography with fluorodeoxyglucose-F18. *Psychiatry Res*. 2008;164(2):143-153. doi:10.1016/j.psychres.2007.11.004
10. Nichols T, Holmes AP. *SnPM13.1.08*. Accessed June 16, 2023. <http://niso.org/Software/SnPM13/>.
11. *REX Toolbox*. NITRC. Updated April 28, 2008. Accessed June 16, 2023. nitr.org/projects/rex/.
12. Bianciardi M. *Brainstem Navigator*. NITRC. Updated January 5, 2022. Accessed June 16, 2023. nitr.org/doi/landing_page.php?table=groups&id=1551&doi=10.25790/bml0cm.96.
13. Singh K, Indovina I, Augustinack JC, et al. Probabilistic template of the lateral parabrachial nucleus, medial parabrachial nucleus, vestibular nuclei complex, and medullary visceromotor nuclei complex in living humans from 7 Tesla MRI. *Front Neurosci*. 2019;13:1425. doi:10.3389/fnins.2019.01425
14. Erro ME, Sabater L, Martínez L, et al. Anti-IgLON5 disease: a new case without neuropathologic evidence of brainstem tauopathy. *Neurol Neuroimmunol Neuroinflamm*. 2020;7(2):e651. doi:10.1212/NXI.0000000000000651
15. Benkert P, Meier S, Schaedelin S, et al. Serum neurofilament light chain for individual prognostication of disease activity in people with multiple sclerosis: a retrospective modelling and validation study. *Lancet Neurol*. 2022;21(3):246-257. doi:10.1016/S1474-4422(22)00009-6