



Combined FET PET/MRI radiomics differentiates radiation injury from recurrent brain metastasis

Philipp Lohmann^{a,b,*,1}, Martin Kocher^{a,b,1}, Garry Ceccon^c, Elena K. Bauer^c, Gabriele Stoffels^a, Shivakumar Viswanathan^a, Maximilian I. Ruge^b, Bernd Neumaier^a, Nadim J. Shah^{a,d}, Gereon R. Fink^{a,e}, Karl-Josef Langen^{a,e}, Norbert Galldiks^{a,c,f}

^a Inst. of Neuroscience and Medicine (INM-3, -4, -5), Forschungszentrum Juelich, Juelich, Germany

^b Dept. of Stereotaxy and Functional Neurosurgery, University of Cologne, Cologne, Germany

^c Dept. of Neurology, University of Cologne, Cologne, Germany

^d Dept. of Neurology, University Hospital RWTH Aachen, Aachen, Germany

^e Dept. of Nuclear Medicine, University Hospital RWTH Aachen, Aachen, Germany

^f Center of Integrated Oncology (CIO), Universities of Cologne and Bonn, Cologne, Germany

ARTICLE INFO

Keywords:

Radiosurgery
Textural feature analysis
Radiation necrosis
Radiation-induced changes
FET PET

ABSTRACT

Background: The aim of this study was to investigate the potential of combined textural feature analysis of contrast-enhanced MRI (CE-MRI) and static O-(2-[¹⁸F]fluoroethyl)-L-tyrosine (FET) PET for the differentiation between local recurrent brain metastasis and radiation injury since CE-MRI often remains inconclusive.

Methods: Fifty-two patients with new or progressive contrast-enhancing brain lesions on MRI after radiotherapy (predominantly stereotactic radiosurgery) of brain metastases were additionally investigated using FET PET. Based on histology ($n = 19$) or clinicoradiological follow-up ($n = 33$), local recurrent brain metastases were diagnosed in 21 patients (40%) and radiation injury in 31 patients (60%). Forty-two textural features were calculated on both unfiltered and filtered CE-MRI and summed FET PET images (20–40 min p.i.), using the software LIFEx. After feature selection, logistic regression models using a maximum of five features to avoid overfitting were calculated for each imaging modality separately and for the combined FET PET/MRI features. The resulting models were validated using cross-validation. Diagnostic accuracies were calculated for each imaging modality separately as well as for the combined model.

Results: For the differentiation between radiation injury and recurrence of brain metastasis, textural features extracted from CE-MRI had a diagnostic accuracy of 81% (sensitivity, 67%; specificity, 90%). FET PET textural features revealed a slightly higher diagnostic accuracy of 83% (sensitivity, 88%; specificity, 75%). However, the highest diagnostic accuracy was obtained when combining CE-MRI and FET PET features (accuracy, 89%; sensitivity, 85%; specificity, 96%).

Conclusions: Our findings suggest that combined FET PET/CE-MRI radiomics using textural feature analysis offers a great potential to contribute significantly to the management of patients with brain metastases.

1. Introduction

Over recent years, the treatment of brain metastasis using radiotherapy has evolved substantially. Treatment options include local postoperative external fractionated radiotherapy, stereotactic radiosurgery, interstitial brachytherapy, and whole-brain radiotherapy (Arvold et al., 2016). All these methods, applied solely or in combination, may lead to local radiation doses that exceed tolerance levels of normal brain tissue and may accordingly result in a radiation injury.

The frequency of which radiation injury occurs depends on the applied method of radiotherapy. After stereotactic radiosurgery, radiation injuries occur in 5–34% of cases (Kohutek et al., 2015; Brown et al., 2017; Kocher et al., 2011; Sneed et al., 2015; Schüttrumpf et al., 2014). In contrast, a radiation injury is uncommon after fractionated (local or whole-brain) radiotherapy alone (incidence, 0–5%) (Andrews et al., 2004; Oehlke et al., 2015; Shin et al., 2015; Connolly et al., 2013) and is also rare after low-dose brachytherapy (Ruge et al., 2011). Typically, after radiosurgery, radiation injuries develop within a median time

* Corresponding author at: Forschungszentrum Juelich, Inst. of Neuroscience and Medicine (INM-4), 52425 Juelich, Germany.

E-mail address: p.lohmann@fz-juelich.de (P. Lohmann).

¹ Both authors have equally contributed to this work.

range of 7–11 months (Kohutek et al., 2015; Brown et al., 2017; Kocher et al., 2011; Sneed et al., 2015; Schüttrumpf et al., 2014). Moreover, in a subgroup of long-term survivors radiation injuries after stereotactic radiosurgery have also been reported after > 5 years (median time, 33 months) (Fujimoto et al., 2018). Unfortunately, neurological signs and symptoms caused by both recurrent brain metastasis and radiation injury are indistinguishable and hence often impose severe clinical problems during the follow-up (Chao et al., 2013).

Contrast-enhanced MRI (CE-MRI) is routinely used in clinical practice for the follow-up of patients with previously irradiated brain metastases. However, recurrent brain metastases cannot easily be differentiated from radiation injury using conventional MRI (Stockham et al., 2012). More recently, the differentiation between radiation injury and recurrence of brain metastasis has been markedly improved by imaging parameters derived from static and dynamic amino acid PET scans, suggesting that a diagnostic accuracy in the range between 80 and 90% can be obtained (Ceccon et al., 2017; Ciccone et al., 2015; Galdiks et al., 2012; Kickingereder et al., 2013; Lizarraga et al., 2014; Terakawa et al., 2008; Tsuyuguchi et al., 2003). However, dynamic FET PET scans require a more costly and time-consuming acquisition, data reconstruction and analysis and, thus, are not yet implemented in clinical routine.

Textural feature analysis of inconclusive lesions on PET (Lohmann et al., 2017) and MR images (Larroza et al., 2015; Nardone et al., 2016; Pallavi et al., 2014; Tiwari et al., 2016) is another promising approach. It is based on the assumption that the microstructure of a process depends on the underlying pathology and is reflected in subtle differences in the radiological image that cannot be detected by means of human perception but can be made accessible by high-dimensional quantitative image analysis often referred to as “radiomics”. It seems likely that such an approach could be improved by combining PET and MR image analysis, which may derive special features based upon complementary tissue properties.

Here, we report for the first time the usefulness of combined PET/MRI radiomics analysis using CE-MRI and FET PET scans in patients with brain metastases. Following simple normalization, reslicing, and resampling procedures of already obtained neuroimages, we demonstrate that freely available radiomics image analysis tools can be used to differentiate brain metastasis recurrence from radiation injury with a high accuracy, particularly when the information from both CE-MRI and FET PET is combined.

2. Patients and methods

2.1. Patients

We previously evaluated in 62 patients after radiotherapy the diagnostic accuracy of dynamic FET PET for the differentiation of brain metastasis recurrence from radiation injury (Ceccon et al., 2017). In order to perform a PET/MRI textural feature analysis, FET PET data and CE-MRI of these patients were re-evaluated. Of these patients, 52 patients (mean age, 55 ± 10 years (y); range 17–75 y; 39 women and 13 men) were eligible for data evaluation. Ten patients had to be excluded because they were investigated on a different PET scanner.

In brief, these patients with brain metastasis, each having at least one newly diagnosed or progressive contrast-enhancing lesion on cerebral MRI, were referred to our center for the differentiation between brain metastasis recurrence and radiation injury. The median time interval between MRI and PET acquisition was 15 days. Prior to the suspicious CE-MRI, brain metastases had been treated with radiotherapy, i.e., stereotactic radiosurgery, whole-brain radiotherapy, interstitial brachytherapy, external fractionated radiotherapy, or combinations thereof. In detail, forty-five patients (87%) received stereotactic radiosurgery, five patients (10%) had fractionated (local or whole-brain) radiotherapy alone, and two patients (4%) were treated with low-dose brachytherapy. The median time between radiotherapy and

Table 1
Patient and treatment characteristics.

Characteristic	Median	Range	n patients
Sex			
Woman			39
Men			13
Total			52
Age (years) at time of PET imaging	56	17–75	
Primary tumor			
Lung (52%)			27
Breast (29%)			15
Kidney (6%)			3
Melanoma (4%)			2
CUP (2%)			1
Other ^a (8%)			4
Type of radiotherapy received before PET			
SRS (48%)			27
SRS and WBRT (37%)			18
Ext. fract. RT (10%)			4
Brachytherapy (4%)			2
WBRT (2%)			1

CUP = cancer of unknown primary; Ext. fract. RT = external fractionated radiotherapy; SRS = stereotactic radiosurgery; WBRT = whole-brain radiotherapy.

^a Colorectal carcinoma (n = 1); Endometrial carcinoma (n = 1); Ewing sarcoma (n = 1); Ovarian cancer (n = 1).

suspicious MRI was 15 months (mo; range, 3–64 mo). All patients gave written informed consent before each FET PET investigation. Patients were retrospectively identified and had been seen from 2006 to 2014. The local ethics committee approved the evaluation of retrospectively collected patient data. Patient characteristics are summarized in Table 1.

The definite diagnosis (brain metastasis recurrence or radiation injury) was based upon histopathology in 19 patients (37%) or follow-up including the clinical course and serial MR imaging in 33 patients (63%). Recurrent disease was anticipated if a new contrast-enhancing lesion appeared at exactly the same site as the previously treated metastasis after initial complete response or if the treated metastasis showed progression in size during follow-up according to Response Assessment in Neuro-Oncology (RANO) criteria for brain metastasis (Lin et al., 2015) (increase of > 20% of the pre-treated volume on CE-MRI) and new neurological deficits or the exacerbation of existing neurological symptoms, prompting a change in treatment.

Radiation injuries in the tissue were assumed if (i) the lesions showed spontaneous shrinkage, remained stable in size, or showed a temporally increase of size followed by a spontaneous shrinkage to or below the initial size on CE-MRI during follow-up (median follow-up, 15 mo; range, 3–63 mo); (ii) neurological deficits remained unchanged; (iii) and no new neurological symptoms occurred. In four cases rated as radiation injury, the follow-up time was shorter than 6 months so that stable disease cannot be completely ruled out. In these cases, the classification as radiation injury was additionally based on a negative FET PET scan.

More details about the patient cohort and the clinical follow-up are provided in Supplementary Table 1.

2.2. MR Imaging

Standard MR imaging procedures comprised T1-weighted contrast-enhanced axial series, T2-weighted, and fluid attenuated inversion recovery (FLAIR) sequences. As described previously, only the axial T1-weighted contrast-enhanced sequences were used for data evaluation (Pallavi et al., 2014).

2.3. FET PET Imaging

The amino acid FET was produced via nucleophilic ¹⁸F-fluorination

with a radiochemical purity > 98%, a specific radioactivity > 200 GBq/μmol, and a radiochemical yield of about 60%, as previously described (Hamacher and Coenen, 2002). All patients fasted for at least 4 h before the PET measurement according to the German guidelines for brain tumor imaging using labelled amino acid analogues (Langen et al., 2011). All patients underwent a dynamic PET scan from 0 to 50 min post injection (p.i.) of 3 MBq of FET per kg of body weight on a stand-alone standard PET scanner (ECAT EXACT HR+, Siemens Medical Systems, Inc.) in 3D mode (32 rings, axial field of view, 15.5 cm). The reconstructed dynamic dataset consisted of 16 time frames (5 × 1 min; 5 × 3 min; 6 × 5 min). Attenuation correction was based on a 10 min transmission scan measured with three rotating line sources (⁶⁸Ge/⁶⁸Ga). Data were corrected for random and scattered coincidences, and dead time prior to iterative reconstruction using the OSEM algorithm (16 subsets, 6 iterations).

2.4. Image pre-processing and VOI definition

Using the software PMOD (version 3.505, PMOD Technologies Ltd., Zurich, Switzerland), the CE-MR images were resliced to a resolution of 1 × 1 × 1 mm. A B0-field correction was not applied. In patients with multiple lesions, only the lesion with the largest volume was used for textural feature analysis, because this method provides reliable results by selecting regions that contain a sufficient number of voxels (> 100 voxels) (Orlhac et al., 2017a). The Volume-of-Interest (VOI) was defined by the maximal extension of the enhancing region on the T1-weighted contrast-enhanced axial images and was manually contoured in all subsequent slices by an experienced radiation oncologist (M.K.) blinded to the etiology of the lesion (i.e., radiation injury or recurrent metastasis). For further analysis, the CE-MR images were used (i) without additional post-processing, or (ii) after application of a high-pass filter using the Laplacian-of-Gaussian 2-dimensional image filter (LoG) with a sigma of 0.5 mm and a matrix size of 5 × 5 pixels implemented in MATLAB (version R2016b, The MathWorks Inc., Natick, MA, USA), or (iii) after application of a high-pass filter using a discrete, first-level 3-dimensional wavelet transformation with the ‘coif1’ wavelet and reconstruction of the higher spatial frequency content in all directions (DWT3). These additional filters enhance the edges of images and are commonly used in textural feature analysis as they make the feature extraction process more sensitive to small-scale changes of tissue properties (Fig. 1) (Kickingeder et al., 2016a; Kickingeder et al., 2016b; Yasaka et al., 2017).

The FET PET VOIs were determined by a 3D auto-contouring process using a TBR of 1.6 or more. This threshold is based on a biopsy-controlled study in which this value separated best between vital tumor and healthy brain parenchyma in FET PET (Pauleit et al., 2005). In cases of non-enhancing PET lesions (*n* = 7), the MR VOIs were registered to the PET images and used for further analysis. No additional filtering was applied for the PET images.

2.5. Radiomic feature extraction

Textural feature analysis was performed using the freely available software LIFEx (Version 3.3, lifexsoft.org) (Nioche et al., 2017). Forty-two features were calculated for each VOI including five statistical indices (minimum, mean, maximum, standard deviation of grey levels from the histogram, and VOI volume), 4 first-order histogram features, 31 second-order features from the grey level co-occurrence matrix (GLCM), neighborhood grey-level different matrix (NGLDM), grey-level run length matrix (GLRLM), and grey-level zone length matrix (GLZLM), and two shape indices (sphericity and compactity). A detailed description of each textural parameter is available in the technical appendix of the LIFEx software (Orlhac et al., 2017a). For the second-order features in MRI and FET PET, intensity resampling was performed using the mean and three standard deviations of the grey levels in the VOI as lower and upper limits and rescaling to 64 bins. In 6 cases

(Patient number 28, 30, 35, 38, 48, 49), the PET VOIs contained < 100 voxels and were therefore excluded from the analysis (Supplementary Table 1) (Orlhac et al., 2017a).

2.6. Radiomic feature selection

Calculating large numbers of features on a limited number of patients potentially includes substantial redundancy and might lead to overfitting and misclassification in modelling. Therefore, feature selection for identification of a useful, restricted subset of features for classification of radiation injury from recurrent brain metastasis was performed. First, the Mann-Whitney-*U* test was used to identify features from MRI and FET PET separately as well as from the combination of both modalities that encode statistically significant (*p* < .05) inter-group differences. Second, the maximum number of features allowed in each single modality model and the combined FET PET/MRI model was restricted to five features according to published recommendations (Harrell Jr. et al., 1996; Vittinghoff and McCulloch, 2007).

2.7. Model generation

The best performing generalized linear model (logistic regression) was generated using the ‘bestglm’ R-package (Version 3.4.1, R Studio, Inc., Boston, MA, USA) by applying the Akaike Information Criterion (Akaike, 1974). The algorithm was parameterized to select the best model that contained a maximum of five variables according to feature selection. Model generation was applied to the features from the two imaging modalities separately as well as to the combined feature set.

2.8. Model validation

The validity of the models for differentiation of recurrent metastasis from radiation injury was assessed using cross-validation (MATLAB, R2017b. Mathworks, Inc., MA, USA). Three commonly used cross-validation methods (leave-one-out, 5-fold, and 10-fold cross-validation) were applied to the models based on the two imaging modalities and the combined model. Additionally, sensitivity, specificity, accuracy, and receiver operating characteristic curves (ROC) were calculated for each modality and the combined feature sets.

3. Results

Recurrent metastatic tumor was found in 21 (40%) and radiation injury in 31 (60%) of 52 patients.

Of the 42 analyzed MRI features, 22 features were significantly more frequent in patients with brain metastasis recurrence than in patients with radiation injury (*p* < .05; 13 features from the unfiltered images, 4 features from the LOG filtered and 5 features from the wavelet filtered images) (Fig. 2, Supplementary Tables 2 and 3). The best logistic regression five-variable model yielded a sensitivity of 67%, a specificity of 90%, and an accuracy of 81% (Table 2). The overall accuracy of the model validation was 71% for leave-one-out cross-validation (LOOCV), 77% for 5-fold cross-validation (CV) and 74% for 10-fold cross-validation. Further details on the model performance and the validation are provided in Table 2.

Similarly, 23 FET PET textural feature values were significantly more frequent in patients with brain metastasis recurrence than in patients with radiation injury (*p* < .05 for 23 features, *p* < .01 for 19 features, *p* < .005 for 8 features; Fig. 2 and Supplementary Table 4). The best logistic regression model including 5 variables yielded a sensitivity to detect a recurrence of 88%, a specificity of 75%, and a diagnostic accuracy of 83% (Table 2). The overall accuracy of the model validation was 72% for leave-one-out cross-validation (LOOCV), 74% for 5-fold cross-validation (CV) and 76% for 10-fold cross-validation. Further details on the model performance and the validation are provided in Table 2. Representative MRI and FET PET images are shown in

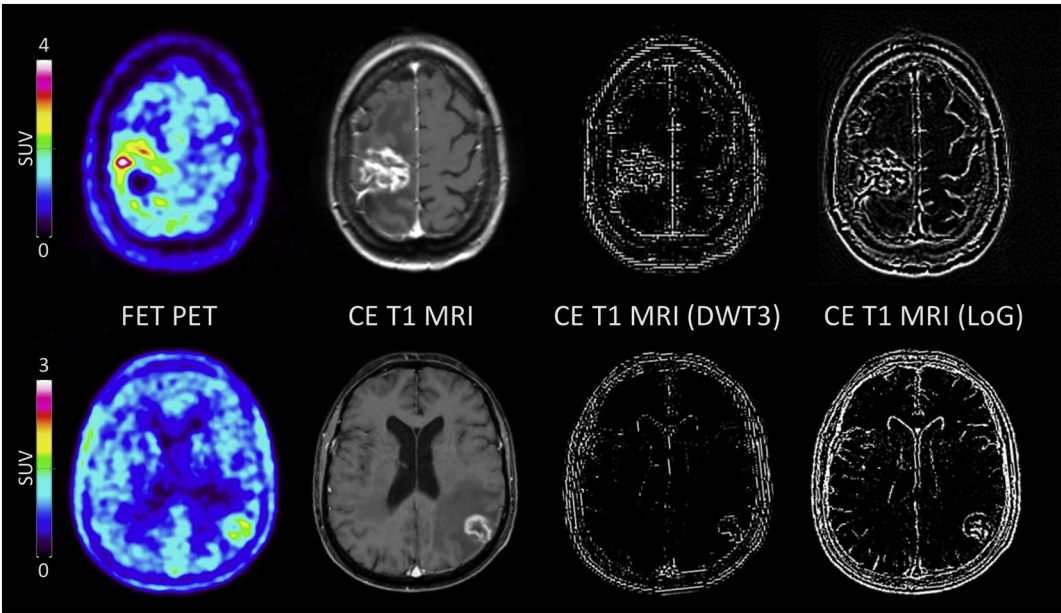

Fig. 1. FET PET images, unfiltered and filtered T1-weighted contrast-enhanced (CE) MR images using discrete 3-dimensional wavelet transformation (DWT3) and Laplacian-of-Gaussian (LoG) filtering in a patient (patient #8) with a histologically confirmed recurrent breast cancer metastasis after whole-brain radiotherapy and radiosurgery (upper panel). The lower panel shows a patient (patient #41) who underwent radiosurgery of a brain metastasis originating from a cancer of unknown primary and developed a radiation injury after 21 months of follow-up.

Fig. 1.

For the combined analysis of MRI and FET PET, 22 MRI features and the 8 most significant FET PET features were used for a logistic regression using the best generalized linear model algorithm. The best performing five-variable model included three features from conventional MR images, one feature from the wavelet-transformed MR images and one FET PET feature and resulted in a sensitivity of 85%, a specificity of 96%, and an accuracy of 89% (Fig. 2 and Table 2). The overall accuracy of the model validation was 83% for leave-one-out cross-validation (LOOCV), 80% for 5-fold cross-validation (CV) and 83% for 10-fold cross-validation. Further details on the model performance and the validation are provided in Table 2.

4. Discussion

In the present study, we evaluated the ability of both MRI and FET PET radiomic features for the differentiation between brain metastasis recurrence and radiation injury in previously irradiated brain metastases of patients who presented with inconclusive MRI findings. The main finding of our study is that textural features derived from CE-MRI and static FET PET increase the diagnostic accuracy for the correct differentiation of radiation injury from brain metastasis recurrence to

almost 90%, compared to each modality alone (82% for CE-MRI, and 83% for FET PET) without the need for a more costly and time-consuming dynamic FET PET acquisition, which is necessary for the evaluation of kinetic PET parameters. Importantly, our analysis was based on standard CE-MRI and static FET PET images that had already been acquired during the routine follow-up of the patients. Thus, no additional measurements or image acquisitions beyond clinical routine were necessary, which speaks for the clinical feasibility of this approach. Although no independent validation cohort was available, the model was validated using cross-validation with different numbers of sub-samples, which is a common procedure for model validation with a limited number of samples. Here, the combined model proved valid in the cross-validation yielding high diagnostic accuracies above 80%.

Over the past years, several studies have demonstrated that amino acid PET alone is a potent imaging method for the identification of treatment-related changes such as pseudoprogression (Galldiks et al., 2015; Kebir et al., 2016a; Kebir et al., 2016b; Galldiks, 2017) or radiation injury (Ceccon et al., 2017; Galldiks et al., 2012; Lohmann et al., 2017) in patients with glioma and brain metastasis. For the differentiation of radiation injury from brain metastasis recurrence, the diagnostic accuracy of static (i.e., tumor/brain ratios) and dynamic FET PET parameters (i.e., time-to-peak values and the slope of time-activity

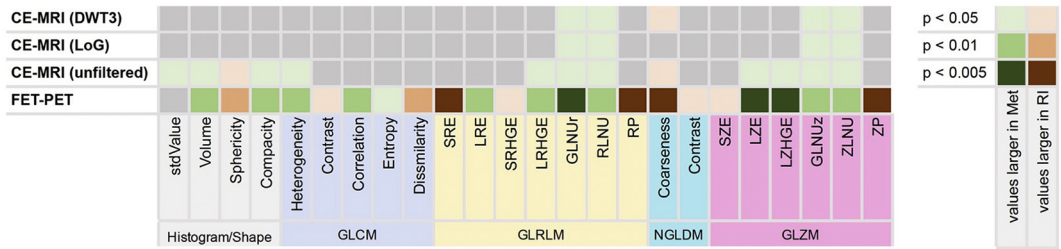

Fig. 2. Heat map for textural features with a significant different distribution (two-sided Mann-Whitney-U-test) in patients with recurrent metastasis (Met) compared to those with radiation injury (RI). DWT3: Discrete 3-dimensional wavelet transformation; GLCM: Grey-level co-occurrence matrix; GLNUr: Grey-level non-uniformity for run; GLNUz: Grey-level non-uniformity for zone; GLRLM: Grey-level run-length matrix; GLZLM: Grey-level zone-length matrix; LoG: Laplacian-of-Gaussian filter; LRE: Long-run emphasis; LRHGE: Long-run high grey-level emphasis; LZE: Long-zone emphasis; LZHGE: Long-zone high grey-level emphasis; NGLDM: Neighborhood grey-level different matrix; RLNU: Run length non-uniformity; RP: Run percentage; SRE: Short-run emphasis; SRHGE: Short-run high grey-level emphasis; SZE: Short-zone emphasis; ZLNU: Zone length non-uniformity; ZP: Zone percentage.

Table 2
Summary of best multivariate models and results from model validation.

	FET PET	CE-MRI	Combined
Included features	PET_Volume PET_GLNuR PET_RLNU PET_LZHGE PET_GLNUz	T1_stdValue T1_Volume T1_Compacity T1_RLNU T1_LoG_ZLNU	T1_LZE T1_GLNUz T1_ZLNU T1_DWT3_GLNUz PET_SRE
Accuracy	83%	81%	89%
Sensitivity	88%	67%	85%
Specificity	75%	90%	96%
AUC	0.91	0.85	0.96
Model validation			
LOOCV	Accuracy	72%	71%
	Sensitivity	77%	81%
	Specificity	65%	57%
	AUC	0.75	0.74
5-fold CV	Accuracy	74%	77%
	Sensitivity	81%	84%
	Specificity	65%	67%
	AUC	0.76	0.75
10-fold CV	Accuracy	76%	74%
	Sensitivity	85%	81%
	Specificity	65%	62%
	AUC	0.79	0.77

AUC: Area under the receiver-operating characteristics curve; CI: Confidence interval; CV: Cross-validation; DWT3: Discrete 3-dimensional wavelet transformation; GLNuR: Grey-level non-uniformity for run; GLNUz: Grey-level non-uniformity for zone; LoG: Laplacian-of-Gaussian filter; LOOCV: Leave-one-out cross-validation; LZE: Long-zone emphasis; LZHG: Long-zone high grey-level emphasis; RLNU: Run length non-uniformity; ZLNU: Zone length non-uniformity.

curves) has been evaluated in a pilot study by Galldiks et al. (2012). By combining these PET parameters, diagnostic accuracy in the range of 80–90% was obtained. Subsequently, these results have been confirmed by Ceccon et al. in a larger group of patients (Ceccon et al., 2017). Recently, Romagna and colleagues reported a similar diagnostic accuracy (Romagna et al., 2016). However, in all these studies, dynamic FET PET parameters that require a time-consuming (i.e., 40–50 min acquisition time) and hence more expensive PET acquisition, were evaluated. To facilitate data acquisition and analysis, Lohmann and colleagues combined for the first-time textural features derived from static FET PET for the discrimination of radiation injury from recurrent brain metastasis and achieved a diagnostic accuracy of 85% without the acquisition of dynamic FET PET scans (Lohmann et al., 2017).

Although amino acid PET and advanced MRI such as perfusion-weighted imaging or chemical exchange saturation transfer are increasingly gaining attention in Neuro-Oncology (Langen et al., 2017; da Silva et al., 2018), to date conventional MRI is the method of choice in brain tumor diagnostics. Several studies have investigated the potential of conventional MRI for differentiation of radiation injury from brain metastasis recurrence. Using conventional MR imaging, Dequesada et al. (2008) defined a quotient calculated from the solid tumor size in T2-weighted MR images relative to the total extension of contrast enhancement that discriminated patients with recurrent brain metastasis after radiosurgery with high specificity (100%) but low sensitivity (15%). Another approach was used by Kano et al. (2010) who found that a diffuse lesion margin on T2-weighted images compared to a well-delineated margin of contrast enhancement on T1-weighted images (“T1/T2-mismatch”) was significantly associated with a higher rate of radiation injury after radiosurgery (sensitivity, 83%; specificity, 91%). However, these approaches were only qualitative, potentially resulting in a high interobserver variability.

Recently, more advanced MRI-based approaches using quantitative image analysis and machine learning methods have been applied for the differentiation of radiation injury from recurrent brain metastasis. Larozza et al. used a support vector machine classification and

extracted 7 predictive features based upon texture analysis resulting in a sensitivity of 83% and a specificity of 82% to detect recurrent metastasis following radiosurgery (Larozza et al., 2015). In another study comprising 25 patients with brain metastasis, when using the five best features Tiwari et al. observed a detection accuracy of 91% in the training set, resulting, however, in a diagnostic accuracy of only 50% in the validation set (Tiwari et al., 2016). A more recent study from Zhang and colleagues used a predictive model after radiosurgery based on MRI features resulting in a diagnostic accuracy of 73% (Zhang et al., 2018).

To the best of our knowledge, this is the first study that combines MR and FET PET radiomics. As CE-MRI and FET PET decode different (patho-)physiological mechanisms that complement each other and may be accessible through textural feature analysis, a combined, multimodal predictor has the potential to outperform single modality models. This assumption is clearly supported by our findings where the combination of both modalities yielded the highest diagnostic performance compared to the single modality models.

As depicted in Fig. 2, many of the textural features that discriminated best between radiation injury and brain metastasis recurrence were found on both MR (unfiltered and filtered) and FET PET images. This is an interesting observation because the underlying mechanisms that determine signal intensities are thought to differ substantially. While the contrast enhancement on MRI represents disruption of the blood-brain barrier (BBB), the increased FET uptake depicted by PET is caused by an overexpression of large neutral amino acid transporters (LAT) leading to an increased accumulation of FET in brain tumors which is not influenced by the BBB permeability (Stegmayr et al., 2017a; Stegmayr et al., 2017b). The observation that the same textural parameters in MRI and FET PET have the highest discriminatory power suggest that patterns of altered amino acid transport and BBB disruption in recurrent metastasis and radionecrosis are altered in the same direction and that there is a fundamental relationship between the physiologically completely different parameters.

Many approaches predominantly in the field of MRI radiomics often use specialized self-developed software that is poorly validated and limits the applicability and accessibility for other groups. Furthermore, high-performance computers are frequently needed for the analysis. In contrast, the software used in the present study is well validated, freely available, and the analysis can be easily performed within a few minutes using routinely acquired multimodal images on a standard computer. In summary, the analysis employed here is readily applicable, easy to implement, and cost-effective.

With regard to the implementation of radiomics into clinical routine, our results warrant further investigation. This should also include a better understanding of the link of specific radiomic features with the underlying pathophysiology, given that it is difficult to translate directly a mathematical description of a radiomic or textural feature into a visual impression or physiological meaning (Orlhac et al., 2017b). In our analysis, patients with brain metastasis recurrence showed a more heterogeneous contrast-enhancement and FET uptake (Fig. 1). Additionally, the shape of the recurrent metastases in both MRI and PET was less spherical compared to radiation injuries (Fig. 1). In the calculated models, particularly features reflecting non-uniformity were dominant and hence achieved higher values in patients with brain metastasis recurrence. Accordingly, findings in recurrent brain metastasis seem to be more heterogeneous than in radiation injuries (Chowdhury et al., 2014; Murrell et al., 2015).

5. Conclusions

In conclusion, our results suggest that combined FET PET and MRI radiomics as assessed by textural feature analysis encode more information than either modality alone and is useful for the differentiation between radiation injury and brain metastasis recurrence. Our results warrant both replication and further investigation into the pathophysiology underlying radiomic features.

Disclosure

This study was partly supported by the Wilhelm Sander-Stiftung, Munich, Germany (No. 2016.069.1 to N.G.). All other authors report no conflicts of interest.

Acknowledgements

The authors thank Suzanne Schaden, Elisabeth Theelen, Trude Plum, Natalie Judov, Silke Frensch, Kornelia Frey, and Lutz Tellmann for assistance in the patient studies; Johannes Ermert, Silke Grafmüller, Erika Wabbals and Sascha Rehbein for radiosynthesis of PET.

Appendix A. Supplementary data

Supplementary data to this article can be found online at <https://doi.org/10.1016/j.nicl.2018.08.024>.

References

- Akaike, H., 1974. A new look at the statistical model identification. *IEEE Trans. Automat. Contr.* 19 (6), 716–723.
- Andrews, D.W., et al., 2004. Whole brain radiation therapy with or without stereotactic radiosurgery boost for patients with one to three brain metastases: phase III results of the RTOG 9508 randomised trial. *Lancet* 363 (9422), 1665–1672.
- Arvold, N.D., et al., 2016. Updates in the management of brain metastases. *Neuro-Oncology* 18 (8), 1043–1065.
- Brown, P.D., et al., 2017. Postoperative stereotactic radiosurgery compared with whole brain radiotherapy for resected metastatic brain disease (NCCTG N107C/CEC.3): a multicentre, randomised, controlled, phase 3 trial. *Lancet Oncol.* 18 (8), 1049–1060.
- Ceccon, G., et al., 2017. Dynamic O-(2-[18F]-fluoroethyl)-L-tyrosine positron emission tomography differentiates brain metastasis recurrence from radiation injury after radiotherapy. *Neuro-Oncology* 19 (2), 281–288.
- Chao, S.T., et al., 2013. Challenges with the diagnosis and treatment of cerebral radiation necrosis. *Int. J. Radiat. Oncol. Biol. Phys.* 87 (3), 449–457.
- Chowdhury, R., et al., 2014. The use of molecular imaging combined with genomic techniques to understand the heterogeneity in cancer metastasis. *Br. J. Radiol.* 87 (1038), 20140065.
- Cicone, F., et al., 2015. Accuracy of F-DOPA PET and perfusion-MRI for differentiating radionecrotic from progressive brain metastases after radiosurgery. *Eur. J. Nucl. Med. Mol. Imaging* 42 (1), 103–111.
- Connolly, E.P., et al., 2013. Involved field radiation therapy after surgical resection of solitary brain metastases—mature results. *Neuro-Oncology* 15 (5), 589–594.
- Dequesada, I.M., et al., 2008. Can standard magnetic resonance imaging reliably distinguish recurrent tumor from radiation necrosis after radiosurgery for brain metastases? A radiographic-pathological study. *Neurosurgery* 63 (5), 898–903.
- Fujimoto, D., et al., 2018. Imaging changes over 18 months following stereotactic radiosurgery for brain metastases: both late radiation necrosis and tumor progression can occur. *J. Neuro-Oncol.* 136 (1), 207–212.
- Galldiks, N.K.-J.L., 2017. Amino acid PET in neuro-oncology: applications in the clinic. *Expert. Rev. Anticancer. Ther.* 17 (5), 395–397.
- Galldiks, N., et al., 2012. Role of O-(2-[18F]-fluoroethyl)-L-tyrosine PET for differentiation of local recurrent brain metastasis from radiation necrosis. *J. Nucl. Med.* 53 (9), 1367–1374.
- Galldiks, N., et al., 2015. Diagnosis of pseudoprogression in patients with glioblastoma using O-(2-[18F]-fluoroethyl)-L-tyrosine PET. *Eur. J. Nucl. Med. Mol. Imaging* 42 (5), 685–695.
- Hamacher, K., Coenen, H.H., 2002. Efficient routine production of the 18F-labelled amino acid O-2-18F fluoroethyl-L-tyrosine. *Appl. Radiat. Isot.* 57 (6), 853–856.
- Harrell Jr., F.E., Lee, K.L., Mark, D.B., 1996. Multivariable prognostic models: issues in developing models, evaluating assumptions and adequacy, and measuring and reducing errors. *Stat. Med.* 15 (4), 361–387.
- Kano, H., et al., 2010. T1/T2 matching to differentiate tumor growth from radiation effects after stereotactic radiosurgery. *Neurosurgery* 66 (3), 486–491.
- Kebir, S., et al., 2016a. Late pseudoprogression in glioblastoma: diagnostic value of dynamic O-(2-[18F]-fluoroethyl)-L-tyrosine PET. *Clin. Cancer Res.* 22 (9), 2190–2196.
- Kebir, S., et al., 2016b. Dynamic O-(2-[18F]-fluoroethyl)-L-tyrosine PET imaging for the detection of checkpoint inhibitor-related pseudoprogression in melanoma brain metastases. *Neuro-Oncology* 18 (10), 1462–1464.
- Kickingereder, P., et al., 2013. Differentiation of local tumor recurrence from radiation-induced changes after stereotactic radiosurgery for treatment of brain metastasis: case report and review of the literature. *Radiat. Oncol.* 8, 52.
- Kickingereder, P., et al., 2016a. Radiomic profiling of glioblastoma: identifying an imaging predictor of patient survival with improved performance over established clinical and radiologic risk models. *Radiology* 280 (3), 880–889.
- Kickingereder, P., et al., 2016b. Large-scale radiomic profiling of recurrent glioblastoma identifies an imaging predictor for stratifying anti-angiogenic treatment response. *Clin. Cancer Res.* 22 (23), 5765–5771.
- Kocher, M., et al., 2011. Adjuvant whole-brain radiotherapy versus observation after radiosurgery or surgical resection of one to three cerebral metastases: results of the EORTC 22952-26001 study. *J. Clin. Oncol.* 29 (2), 134–141.
- Kohutek, Z.A., et al., 2015. Long-term risk of radionecrosis and imaging changes after stereotactic radiosurgery for brain metastases. *J. Neuro-Oncol.* 125 (1), 149–156.
- Langen, K.J., et al., 2011. German guidelines for brain tumour imaging by PET and SPECT using labelled amino acids. *Nuklearmedizin* 50 (4), 167–173.
- Langen, K.J., et al., 2017. Advances in neuro-oncology imaging. *Nat. Rev. Neurol.* 13 (5), 279–289.
- Larrosa, A., et al., 2015. Support vector machine classification of brain metastasis and radiation necrosis based on texture analysis in MRI. *J. Magn. Reson. Imaging* 42 (5), 1362–1368.
- Lin, N.U., et al., 2015. Response assessment criteria for brain metastases: proposal from the RANO group. *Lancet Oncol.* 16 (6), e270–e278.
- Lizarraga, K.J., et al., 2014. (18)F-FDOPA PET for differentiating recurrent or progressive brain metastatic tumors from late or delayed radiation injury after radiation treatment. *J. Nucl. Med.* 55 (1), 30–36.
- Lohmann, P., et al., 2017. Radiation injury vs. recurrent brain metastasis: combining textural feature radiomics analysis and standard parameters may increase 18F-FET PET accuracy without dynamic scans. *Eur. Radiol.* 27 (7), 2916–2927.
- Murrell, D.H., et al., 2015. Understanding heterogeneity and permeability of brain metastases in murine models of HER2-positive breast cancer through magnetic resonance imaging: implications for detection and therapy. *Transl. Oncol.* 8 (3), 176–184.
- Nardone, V., et al., 2016. Prognostic value of MR imaging texture analysis in brain non-small cell lung cancer oligo-metastases undergoing stereotactic irradiation. *Cureus* 8 (4), e584.
- Nioche, C., et al., 2017. A freeware for tumor heterogeneity characterization in PET, SPECT, CT, MRI and US to accelerate advances in radiomics. *J. Nucl. Med.* 58, 1316.
- Oehlke, O., et al., 2015. Whole brain irradiation with hippocampal sparing and dose escalation on multiple brain metastases: local tumour control and survival. *Strahlenther. Onkol.* 191 (6), 461–469.
- Orlhac, F., Nioche, C., Buvat, I., 2017a. Texture Protocol - Technical Appendix. *LIFEx.org*.
- Orlhac, F., et al., 2017b. Understanding changes in tumor textural indices in PET: a comparison between visual assessment and index values in simulated and patient data. *J. Nucl. Med.* 58 (3), 387–392.
- Pallavi, T., et al., 2014. Texture descriptors to distinguish radiation necrosis from recurrent brain tumors on multi-parametric MRI. *Proc. SPIE Int. Soc. Opt. Eng.* 9035, 90352B.
- Pauleit, D., et al., 2005. O-(2-[18F]-fluoroethyl)-L-tyrosine PET combined with MRI improves the diagnostic assessment of cerebral gliomas. *Brain* 128 (Pt 3), 678–687.
- Romagna, A., et al., 2016. Suspected recurrence of brain metastases after focused high dose radiotherapy: can [(18)F]FET-PET overcome diagnostic uncertainties? *Radiat. Oncol.* 11 (1), 139.
- Ruge, M.L., et al., 2011. Comparison of stereotactic brachytherapy (125 iodine seeds) with stereotactic radiosurgery (LINAC) for the treatment of singular cerebral metastases. *Strahlenther. Onkol.* 187 (1), 7–14.
- Schütttrumpf, L.H., et al., 2014. Prognostic factors for survival and radiation necrosis after stereotactic radiosurgery alone or in combination with whole brain radiation therapy for 1-3 cerebral metastases. *Radiat. Oncol.* 9, 105.
- Shin, S.M., et al., 2015. Resection followed by involved-field fractionated radiotherapy in the management of single brain metastasis. *Front. Oncol.* 5, 206.
- da Silva, N.A., et al., 2018. Hybrid MR-PET of brain tumours using amino acid PET and chemical exchange saturation transfer MRI. *Eur. J. Nucl. Med. Mol. Imaging* 45 (6), 1031–1040.
- Sneed, P.K., et al., 2015. Adverse radiation effect after stereotactic radiosurgery for brain metastases: incidence, time course, and risk factors. *J. Neurosurg.* 123 (2), 373–386.
- Stegmayr, C., et al., 2017a. Influence of blood-brain barrier permeability on O-(2-[18F]-fluoroethyl)-L-tyrosine uptake in rat gliomas. *Eur. J. Nucl. Med. Mol. Imaging* 44 (3), 408–416.
- Stegmayr, C., et al., 2017b. Influence of Bevacizumab on Blood-Brain Barrier Permeability and O-(2-[18F]-fluoroethyl)-L-Tyrosine Uptake in Rat Gliomas. *J. Nucl. Med.* 58 (5), 700–705.
- Stockham, A.L., et al., 2012. Conventional MRI does not reliably distinguish radiation necrosis from tumor recurrence after stereotactic radiosurgery. *J. Neuro-Oncol.* 109 (1), 149–158.
- Terakawa, Y., et al., 2008. Diagnostic accuracy of 11C-methionine PET for differentiation of recurrent brain tumors from radiation necrosis after radiotherapy. *J. Nucl. Med.* 49 (5), 694–699.
- Tiwari, P., et al., 2016. Computer-extracted texture features to distinguish cerebral radionecrosis from recurrent brain tumors on multiparametric MRI: a feasibility study. *AJNR Am. J. Neuroradiol.* 37 (12), 2231–2236.
- Tsuyuguchi, N., et al., 2003. Methionine positron emission tomography of recurrent metastatic brain tumor and radiation necrosis after stereotactic radiosurgery: is a differential diagnosis possible? *J. Neurosurg.* 98 (5), 1056–1064.
- Vittinghoff, E., McCulloch, C.E., 2007. Relaxing the rule of ten events per variable in logistic and Cox regression. *Am. J. Epidemiol.* 165 (6), 710–718.
- Yasaka, K., et al., 2017. Precision of quantitative computed tomography texture analysis using image filtering: a phantom study for scanner variability. *Medicine (Baltimore)* 96 (21), e6993.
- Zhang, Z., et al., 2018. A predictive model for distinguishing radiation necrosis from tumour progression after gamma knife radiosurgery based on radiomic features from MR images. *Eur. Radiol.* 18 (6), 2255–2263.